## Investigation of Mast Cell Distribution in the Ovine Oviduct During Oestral and Luteal Phases of the Oestrous Cycles<sup>[1]</sup>

Aytül KÜRÜM <sup>1</sup> Asuman ÖZEN <sup>2</sup> Siyami KARAHAN <sup>1</sup> Ziya ÖZCAN <sup>2</sup>

<sup>(1)</sup> This study had been presented at XII. National Congress of Histology and Embryology (27-30 May 2014, Ankara - Turkey)

<sup>1</sup> Kırıkkale University, Faculty of Veterinary Medicine, Department of Histology and Embryology TR-71451 Kırıkkale -TURKEY

<sup>2</sup> Ankara University, Faculty of Veterinary Medicine, Department of Histology and Embryology, TR-06110 Ankara - TURKEY

#### Article Code: KVFD-2014-11398 Received: 15.04.2014 Accepted: 28.06.2014 Published Online: 05.08.2014

#### Abstract

Mast cells are heterogeneous cell populations that play significant roles in many organs and systems and involve various physiological processes. We aimed to evaluate mast cells in the ovine oviduct mucosa by means of their staining and ultrastructural characteristics. The ovine oviduct samples of Akkaraman breed were collected from the slaughterhouse and they are categorized as luteal and oestral phases. They were fixed either with 10% formalin or IFAA and stained with Toluidine blue and Alcian blue and Safranin O (Ab/SO). Mast cells were located near blood vessels and basal membrane. Compared to 10% formalin fixed tissues, the number of mast cells were higher in IFAA fixed tissues (P=0.003). Importantly all mast cells Ab(+) and SO(-) so that they were categorized as mucosal type. The number of mast cells did not differ between luteal and oestral phases (P>0.05). However, there were significant differences among different regions of the oviduct with a less count in the isthmus regions (P=0.006). Transmission electron microscopy revealed that the oviduct mast cells contained two types of granules: an electron lucent, electron dense. Some electron lucent granules contained an eccentrically located crystal-like structure. The significance of less mast cell counts in the isthmus and the eccentrically located single crystal-like structure should be further investigated in future studies.

Keywords: Mast cell, Oviduct, Ovine, Sexual cycle, Electron microscopy

# Östral ve Luteal Dönemlerdeki Koyunların Oviduktunda Mast Hücrelerinin İncelenmesi

#### Özet

Mast hücreleri birçok organ ve sistemdeki çeşitli fizyolojik süreçlerde önemli rolleri bulunan heterojen hücre topluluğudur. Bu çalışmada koyun ovidukt mukozasındaki mast hücrelerini boyanma özellikleri ve ince yapı düzeyinde incelemeyi amaçladık. Mezbahanede kesim sırasında östral ve luteal dönemleri Akkaraman koyunlarının oviduct örnekleri alındı. Alınan örnekler %10 formol ve IFAA ile tespit edilerek Toluidin blue ve Alcian blue-Safranin O (Ab/SO) ile boyandı. Mast hücrelerinin, kan damarlarının ve ovidukt epitelinin bazal membranına yakın olarak yerleştiği görüldü. IFAA ile tespit edilen dokulardaki mast hücre sayısının %10 formolle tespit edilen dokulara göre daha fazla olduğu belirlendi (P=0.003). Dikkat çekici olarak mast hücrelerinin tamamının Ab(+) ve SO(-) olduğu görüldü. Luteal ve östral dönemler arasında mast hücre sayısı yönünden fark bulunamadı (P>0.05). Fakat ovidukt bölgeleri arasında istatistiksel olarak önemli fark vardı ve mast hücre sayısı istmusta daha azdı (P=0.006). Elektron mikroskobik incelemelerde mast hücrelerinin elektron açık ve elektron koyu olmak üzere iki tip granül içerdiği ortaya konuldu. Bazı elektron açık granüllerde eksantrik yerleşimli elektron koyu kristal benzeri bir yapının varlığı gözlendi. İstmusta mast hücrelerinin daha az sayıda görülmesinin ve granüllerdeki eksantrik yerleşimli kristal benzeri yapının daha sonraki çalışmalarda araştırılması önemlidir.

Anahtar sözcükler: Mast hücresi, Ovidukt, Koyun, Seksüel siklus, Elektron mikroskop

## **INTRODUCTION**

Mast cells are connective tissue cells that contain numerous basophilic granules in the cytoplasm and

exhibit strong metachromasia due to heparin and highly sulfated proteoglycans present in their granules <sup>[1]</sup>.

<sup>x20</sup> İletişim (Correspondence)

# +90 532 7280729

aytululum@hotmail.com

Taking origin from the bone marrow, mast cells circulate in the blood stream without presence of granules and subsequently migrate to connective tissue sites and then differentiate to mature types that begin synthesis of specific granules<sup>[2]</sup>. Based on staining feature, size, and location, mast cells are classified, especially in rodents, into two groups: atypical mucosal mast cells (MMC) and typical connective tissue cells (CTMC)<sup>[3]</sup>. While MMCs are found especially in the lamina propria of the gastrointestinal (GI) tract and respiratory canal, CTMCs are found in the peritoneum, skin, and submucosa of the GI tract<sup>[4]</sup>. Mast cells can also be classified based on protease contents of the granules. The first type only contains tryptase such that MMCs are categorized in this category. The second type contains chymase carboxypeptidase and catepsin in addition to tryptase such that CTMCs are categorized in this category. The third type contains chymase and carboxy peptidase<sup>[5]</sup>. Such proteases directly affect tissues in which they are located <sup>[6]</sup>. Under influence of various mediators released into vicinity of connective tissue, mast cells can differentiate to each type, from MMC to CTMC and CTMC to MMC<sup>[4]</sup>.

Mast cells are commonly found in connective tissues of the several organs and they play critical roles in hypersensitivity reactions and bacterial inflammations <sup>[4]</sup>. In addition, mast cells have critical roles in angiogenesis, inflammation and tissue regeneration <sup>[7]</sup>. Located near vasculature, numerous mast cells are found in skin and mucosa. In addition their critical roles in innate immunity, they also have roles in required immune response <sup>[8]</sup>. Among the mast cell granule contents are histamine and heparin, which are known to induce vascularization and endothelial cell proliferation <sup>[4]</sup>.

In the reproductive tract, mast cells contribute to cellular immune response and to formation of the antibacterial barrier <sup>[7]</sup>. It is known that heparin is physiologically important for sperm capasitation <sup>[9]</sup>. It has been proclaimed that histamine inhibits cytotoxic lymphocyte activity <sup>[10]</sup>. In turn, reproductive hormones estrogen and progesterone can activate mast cells through receptors <sup>[11]</sup>. In response to estrodiol, mast degranulate and release a variety of bioactive substance. For instance, an *in vitro* study showed that estrodiol increases histamine release from rat mast cells <sup>[7]</sup>. Histamine increases the capillary permeability in the ovarium during ovulation. Increase in blood flow and vascular leakage result in edema in the oviduct <sup>[12]</sup>.

Hormonal changes during sexual cycle may influence mast cell metabolism as they respond to sexual hormones. The mast cell involvement in physiology of the female reproductive tract and hormonal influence on mast cells as well as cascade of events following mast cell degranulation are still of a scientific interest <sup>[11]</sup>. The oviduct is an important region of the reproductive tract for being the fertilization sites. Mast cells are considered as important components of the reproductive physiology as bioactive

molecules contained in granules directly involved in several physiological events such as vasodilatation and vasoconstrictions, which are very common during the sexual cycle. In support to this notions, histamine and 5-hydroxytriptamine (5-HT), commonly found in mast cells granules, are present in high concentration in the rat oviduct <sup>[12]</sup>. The sheep is an economically important domestic animal and, thus, we aimed to investigate mast cell distribution and ultrastructural characteristic of the ovine mast cells present in the oviduct.

## **MATERIAL and METHODS**

The oviduct samples were collected from the Kazan Slaughterhouse. The ovine oviduct samples were collected from 14 sheep of Akkaraman breed, 7 samples representing oestral phase and 7 samples representing luteal phase of the sexual cycle. The phase of the sexual cycle was determined based on macroscopic evaluation of the ovarium <sup>[13]</sup> and RIA <sup>[14]</sup> test to determine progesterone concentration on blood samples collected at slaughter.

For light microscopic evaluation, the oviduct samples were further divided into three parts: fimbria, ampulla and isthmus. Such subregions were divided into two pieces and one piece was fixed in 10% formalin and the other was fixed in isotonic formaldehyte acetic acid (IFAA). Following routine histological procedure, all samples were embedded in paraffin blocks<sup>[3]</sup>. From the paraffin blocks, 5 µm thick two consecutive sections were cut for Toluidine blue and Safranin O staining. Such a double consecutive sectioning was repeated with a 30 µm interval for 10 times. One section was stained with 0.5% Toluidine blue (pH 4) prepared in Mc Ilvaine's citric acid disodium phosphate buffer and the other section was stained with Alcian blue/ Safranin O (Ab/SO) <sup>[15,16]</sup>. On a same slide, an IFAA fixed and a 10% formalin fixed sample were placed and stained. For staining positive control, the rat intestine and rat skin were used for MMC and CTMC, respectively.

For Transmission Electron Microscopy, a modified Karnovsky's method was followed <sup>[17,18]</sup>. Briefly, tissues were pre-fixed in gluteraldehyte-paraformaldehyte (pH 7.4) for 24 h, washed in cocdylate buffered for 3 h, and further fixed in 1% osmic acid for 2 h. Tissues were then kept in 0.5% uranyl acetate for 2 h, in graded alcohol, and propylene oxide and then embedded in Araldite M. The 300-400 Angstrom thick sections cut from these blocks were contrasted according to the Veneable and Coggeshall <sup>[19]</sup> methods and evaluated using the Carl Zeiss EM 9S-2 model transmission electron microscopy.

Mast cells in the lamina propria of the oviduct were counted in the Toluidine blue stained sections according to previously used methods <sup>[18,20]</sup>. Briefly, using an 100 -square ocular micrometer (eye piece graticule), mast cells were counted in per unit at the 40x objective. For each

section, 10 randomly selected areas were counted. Then all counted data of per unit area were converted into the number of mast cells in 1 mm<sup>2</sup> area.

Data processing was performed with the SPSS 15.0 (SPSS, Inc., Chicago, IL, USA). The normality of all data was assessed by Shapiro-Wilk Test. To compare the IFAA fixation with formol fixation, Mann Whitney U Test was used. The difference between oestral and luteal phase within the same oviduct region were assessed with either Mann Whitney U Test or Student T-test. The numerical distribution (mm<sup>2</sup>) of mast cells with %10 formol fixation in the various regions of the oviduct during the luteal and oestral phases was evaluated by Kruskall-Wallis analysis of variance. *Post hoc* comparisons were performed using *Mann-Whitney U test with Bonferroni corrected*. Other parameters were analyzed by One-way analysis of variance (ANOVA). When the *F* values were significant, Duncan's

Multiple Range Test was performed. *P* values less than 0.05 were considered as significant for all statistical calculations; however, in *Mann Whitney U test with Bonferroni corrected*, P value less than 0.016 was considered as significant.

### RESULTS

Mast cells were generally localized to vessel surroundings and near the basal membrane (*Fig. 1A*). Mast cells in Toluidine blue stained sections were observed oval in shape with metachromatically stained cytoplasmic granules and easily distinguishable nucleus (*Fig. 1B*). Metachromasia was more prominent in the IFAA fixed tissues.

Mast cells were present in various tunics of the oviduct; however, we only counted those in the lamina propria. In general, IFAA fixed oviduct samples exhibited a higher number of mast cells compared to formalin

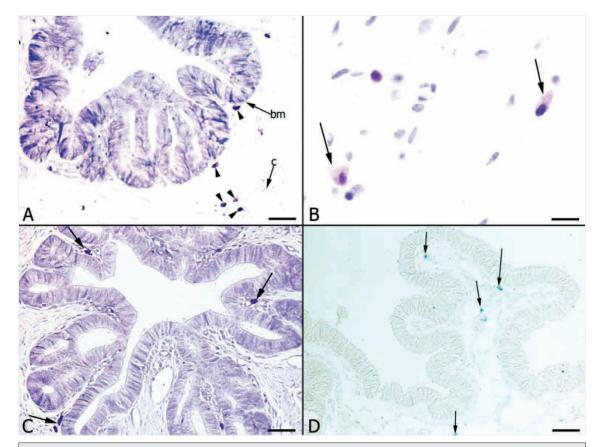

**Fig 1.** Light microscopic views of the ovine oviduct mast cells. **A**- Mast cells (*arrow heads*) are located around capillaries (c) and near the basal membrane (bm) as exemplifies in this ampulla region, **B**- Ovine oviduct mast cells (*arrows*) in higher magnification obtained in the fimbria, **C**- In the isthmus, the number of mast cells (*arrows*) is limited, but well illustrated in IFAA fixed samples, **D**- As exemplified this section of the fimbria, all oviduct mast cells in alcian blue/safranin O staining (Ab/SO) are Ab(+) and SO(-) A: oestral phase, IFAA fixation, B: luteal phase, 10% formalin, C: oestral phase, IFAA fixation, and D: oestral and 10% formalin fixation. Toluidine blue staining (A, B and C) and Alcian blue/Safranin O staining (D). Bar=120 µm in A and C, 40 µm in B and 160 µm in D

**Şekil 1.** Koyun ovidukt mast hücrelerinin ışık mikroskopik görüntüsü. **A**- Mast hücreleri *(ok başları)* kapillerlerin çevresinde (c) ve bazal membran (bm) yakınlarında görüldü, ampulla, **B**- Koyun ovidukt mast hücrelerinin *(oklar)* daha yüksek büyütmedeki görüntüsü, fimbriya, **C**- İstmusta mast hücre sayısı *(oklar)* sınırlıydı, ancak IFAA ile tespit edilen dokularda daha iyi belirlendiler, **D**- Resimdeki fimbriya bölgesinde görüldüğü gibi tüm ovidukt mast hücreleri Ab(+) ve SO (-) boyandı. A: östral dönem, IFAA tespiti, B: luteal dönem, %10 formol tespiti, C: östral dönem, IFAA tespiti, D: östral dönem, %10 formol tespiti. Toluidine blue boyaması (A, B ve C) and Alcian blue/Safranin O boyaması (D). Bar A ve C'de 120 μm, B'de 40μm ve D'de 160 μm

fixed oviduct samples, both in oestral and luteal phase (P=0.003) (*Table 1*). No statistically significant difference was detected between oestral and luteal phase within the same oviduct regions and same fixative (P>0.05). The number of mast cells per counted area in different regions of the oviduct for luteal and oestral phases was presented in *Table 2* and *Table 3*.

In formalin fixed samples (*Table 2*), there were significant differences among different regions of the oviduct both luteal and estral phases (P=0.006). The isthmus has significantly less mast cell counts compared to the other regions (*Fig. 1C*). The ampulla tends to have a higher number of mast cells compared to the fimbria, but difference is not significant (P>0.05).

| <b>Table 1.</b> The numerical distribution (mm <sup>2</sup> ) of mast cells in the ovine oviduct segments during sexual cycle (oestral and luteal phases): comparison of IFAA and 10% formalin fixation |               |                     |         |  |  |  |  |  |  |
|---|---------------|---------------------|---------|--|--|--|--|--|--|
| <b>Tablo 1.</b> Seksüel siklusta (östral ve luteal dönem) ovidukt bölümlerindeki (mm <sup>2</sup> ) mast hücrelerinin sayısal dağılımı: IFAA ve %10 formolde karşılaştırılması                          |               |                     |         |  |  |  |  |  |  |
| Parameter   | IFAA Fixation | 10% Formol Fixation | P value |  |  |  |  |  |  |
| Relative number of mast cells   | 88±9.11*      | 50.67±6.47          | 0.003   |  |  |  |  |  |  |

The data were expressed as mean ± standart error. \* There was a significantly difference between the groups within the same row

**Table 2.** The numerical distribution (mm<sup>2</sup>) of mast cells in the various regions of 10% formol fixed ovine oviduct samples collected during the luteal and oestral phases

| Tablo 2. %10 formalinle tespit edilmiş östral ve luteal dönemlerdeki koyun ovidukt örneklerinin farklı bölgelerindeki (mm²) mast |
|--|
| hücrelerinin sayısal dağılımı  |

| Phase of the Oestrous Cycle | n | Ampulla      | Isthmus                  | Fimbria      | P value |
|-----------------------------|---|--------------|--------------------------|--------------|---------|
| Luteal phase                | 7 | 82.29±11.80ª | 11.43±2.95 <sup>b</sup>  | 61.71±15.78ª | 0.006   |
| Oestral phase               | 7 | 82.29±15.39ª | 11.43±11.43 <sup>b</sup> | 54.86±9.14ª  | 0.006   |

Data were analyzed with Kruskal Wallis test. Data were given as mean  $\pm$  standard error. Mean values within the same row with different superscripts letters (<sup>a, b</sup>) are significantly different

**Table 3.** The numerical distribution (mm<sup>2</sup>) of mast cells in the various regions of IFAA fixed ovine oviduct samples collected during the luteal and estral phases

Tablo 3. IFAA ile tespit edilmiş östral ve luteal dönemlerdeki koyun ovidukt örneklerinin farklı bölgelerindeki (mm²) mast hücresinin sayısal dağılımı

| Phase of the Oestrous Cycle | n | Ampulla       | Isthmus                 | Fimbria       | P value |
|-----------------------------|---|---------------|-------------------------|---------------|---------|
| Luteal phase                | 7 | 134.86±24.90ª | 29.71±6.47 <sup>ь</sup> | 105.14±18.76ª | 0.002   |
| Oestral phase               | 7 | 102.86±21.48  | 57.14±19.08             | 98.29±19.26   | NS      |

The data were analyzed with One way ANOVA. Data were given as mean  $\pm$ standart error. Mean values within the same row with different superscript letters (<sup>a,b</sup>) are significantly different, NS: Not significant

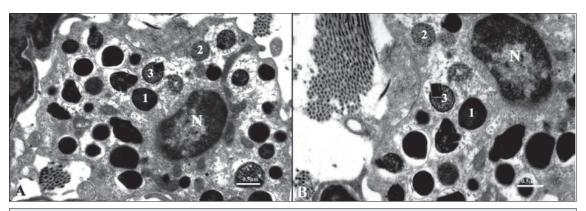

**Fig 2.** Transmission electron microscopic features of the ovine oviduct mast cells. **A**- Mast cells have an electron dense (1) and an electron lucent (2) granules. Some electron lucent granules have an eccentrically located crystal-like structure (3). **B**- The higher magnification of the mast cell granules. Luteal phase, isthmus (A,B)

**Şekil 2.** Koyun ovidukt mast hücrelerinin elektron mikroskobik özellikleri. **A**- Mast hücreleri elektron koyu (1) ve elektron açık (2) granüller içermektedir. Bazı elektron açık granüller eksantrik yerleşimli kristal benzeri yapı taşımaktadır (3). **B**- Mast hücre granüllerinin daha yüksek büyütmedeki görüntüsü. Luteal dönem, istmus (A,B)

In IFAA fixed samples (*Table 3*), there were significant differences among different regions of the oviduct during the luteal phase (P=0.002). Similar to formalin fixed tissues of the luteal phase, the isthmus has significantly less mast cell counts compared to the other regions and the ampulla tends to have a higher number of mast cells compared to the fimbria, but difference is not significant (P>0.05). On the other hand, the regional differences during oestral phase was insignificant although the isthmus considerably less mast cell counts (P>0.05).

In Ab/SO stained tissues, mast cells Ab(+) and SO(-) in all regions of the oviduct in both oestral and luteal phase samples (*Fig. 1C*).

In transmission electron microscopic evaluation, the oviduct mast cells exhibited two types of cytoplasmic membrane bound granules: electron dense, electron lucent granules (*Fig. 2A,2B*). Some electron lucent granules had an eccentrically located crystal structure (*Fig. 2A,2B*).

### DISCUSSION

Mast cells execute numerous biological activities due to a wide range of bioactive molecules they contain in granules <sup>[4]</sup>. Mast cells with different types of granules may locate in different regions of the body. Based on their fixation and histochemical staining characteristics, mast cells were classified especially in rodents into two categories: MMC and CTMC<sup>[3]</sup>. The MMC granules contain chondroitin sulfate and little histamine contents; on the other hand, the CTMC granules contain heparin and higher amount of histamine content. MMCs are resistant to metachromatic staining when fixed in formalin based fixatives <sup>[4,21]</sup>. They can better preserve staining features in Carnoy's fixatives and fixatives containing acetic acid and low concentrated formalin and they are best stained with cationic dyes <sup>[6]</sup>. Due to formalin sensitivity of MMCs, Toluidine blue can stain well both MMCs and CTMCs in IFAA fixed tissues [3]. Mast cells studies conducted on the bovine uterus <sup>[22]</sup> and canine skin <sup>[23]</sup> indicated that the mast cell counts in IFAA fixed tissues were higher. Similarly, the results the present study indicated that the IFAA fixed ovine oviduct of Akkaraman breed had a higher number of mast cells per counter area in all regions. Thus, we also think that ovine mast cells exhibited some sensitivity to formalin. In the present study, we presumed that both types of mast cells (MMC and CTMC) were stained with toluidin blue in IFAA fixed ovine oviduct tissues. However, in AB/Safranin O staining, another staining technique used in differentiation between MMC and CTMC <sup>[16]</sup>, we did not find any evidence regarding CTMC presence as all samples were Safranin O negative. It has been used to observe mast cell heterogeneity in various species. For instance, in bovine oviduct and ovarium <sup>[18,24]</sup> and uterus <sup>[22]</sup> mast cells in AB/Safranin O staining were AB(+) and SO(-). Similarly, the AB/SO combined technique to determine

mast cell heterogeneity in the goat reproductive tract resulted in AB(+) and SO(-)<sup>[25]</sup>. Mast cells in the ovine respiratory system were AB(+) reactive <sup>[26]</sup>. In the present study, mast cells in the ovine oviduct were determined as AB(+) and SO(-). Such staining characteristics in the present study indicate that mast cells in the ovine oviduct are MMCs and CTMCs are either absent or limited in number. Furthermore, the ovine oviduct was similar to the bovine and caprine reproductive systems by means of mast cell staining feature. In the mean time, one should not forget that each mast cell type interchanges phenotypically to another type <sup>[4]</sup>. In our study, IFAA fixation did not affect AB/SO staining as all mast cells in formalin and IFAA fixed tissues were AB(+) and SO(-).

The oviduct is an import part of the genital tract as it is the place for fertilization and fosters embryo during embryogenesis <sup>[27]</sup>. As reported by two previous studies <sup>[10,24]</sup>, the number of mast cells increases in the bovine oviduct mucosa especially in the isthmus during the luteal phase of the cycle. On the other hand, the number of mast cells increases in the bovine ovarium during the oestral phase compared to luteal phase <sup>[18]</sup>. Another study <sup>[22]</sup> reported that the number of mast cells in the cow endometrium increased during the luteal phase of the cycle. In the present study, the number mast cells in the lamina propria of the ovine oviduct did not change significantly between luteal and oestral phases of the cycle. However, there were significant differences among the oviduct regions. The isthmus had a less number of mast cell counts. As the isthmus serves as a sperm reservoir prior to fertilization, the significance of less mast cell counts in the isthmus should be investigated with respect to sperm deposition and microphysiology of the region.

Electron microscopic studies revealed that mast cells in the bovine endometrium <sup>[22]</sup>, oviduct <sup>[24]</sup> and ovarium <sup>[18]</sup> contain two types of granules, one of which contains thin particular granules and the other one contains homogenous granules. Similar types of granules have been reported in mast cells found in the ovine respiratory system <sup>[26]</sup>. In addition to these two types, a third type has been defined, an intermediate type, between the former two types by means of electron density <sup>[26]</sup>. We classified the ovine oviduct mast cell granules into two categories: an electron dense and electron lucent. Notably, an eccentrically located electron dense crystal-like structure with well define edges was located in some of the electron lucent granules. It is known that the electron density and physical characteristics of the granule contents of mast cells granules is related to biochemical properties of mast cell granules, in which a number of bioactive molecules are entrapped <sup>[26]</sup>. Crystals with different shapes have been reported on human mast cells <sup>[28]</sup>. The significance of the eccentrically located crystal-like structure in the ovine mucosal mast cells should be further investigated.

In conclusion, mast cells in the lamina propria of the oviduct are classified as MMCs since they are AB(+) and SO(-). They are generally located near blood vessels. Mast cells are also found near the basal membrane. The number of mast cells in the lamina propria of the oviduct is not different between luteal and oestral phases. However, there are significant differences among different regions of the oviduct with a less count in the isthmus regions, significance of which should be investigated. The oviduct mast cells contain two types of granules: an electron lucent, electron dense. Some electron lucent granules contain an eccentrically located crystal-like structure. Such crystal-like structure should be further investigated for their content and biological significance.

#### REFERENCES

**1. Samuelson DA:** Connective Tissue. **In**, Textbook of Veterinary Histology. 78, Saunders Elsevier, Missouri, 2007.

**2. Ross MH, Pawlina W:** Histology A Text and Atlas. Connective Tissue 5<sup>th</sup> ed., 169 Lippincott Williams and Wilkins, Philadelphia, 2006.

**3. Enerbach L:** Mast cells in rat gastrointestinal mucosa. 1. Effects of fixation. *Acta Pathol Microbiol Scand*, 66, 289-302, 1966.

**4. Welle M:** Development, significance, and heterogeneity of mast cells with particular regard to the mast cell-specific proteases chymase and tryptase. *J Leukocyte Biol*, 61, 233-245, 1997.

**5. Eurell JA, Sicle DCV:** Connective and Supportive Tissues. **In,** Eurell JA, Frappier BLF (Eds): Dellmann's Textbook of Veterinary Histology. 6<sup>th</sup> ed., 34-35, Blackwell Publishing, 2006.

**6. Gurish MF, Austen KF:** Developmental origin and functional specialization of mast cell subset. *Immunity*, 37, 25-33, 2012.

**7. Walter J, Klein C, Wehrend A:** Distribution of mast cells in vaginal, cervical and uterine tissue of non-pregnant mares: Investigations on correlations with ovarian steroids. *Reprod Dom Anim*, 47, 29-31, 2012.

8. Heib V, Becker M, Taube C, Stassen M: Advances in the understanding of mast cell function. *Br J Haematol*, 142, 683-694, 2008.

**9.** Parrish JJ, Susko-Parrish JL, Handrow RR, Sims MM, First NL: Capacitation of bovine spermatozoa by oviduct fluid. *Biol Reprod*, 40, 1020-1025, 1989.

**10. Du Bois JA, Wordinger RJ, Dickey JF:** Tissue concentration of mast cells and lymphocytes of the bovine uterine tube (oviduct) during the estrous cycle. *Am J Vet Res,* 41, 806-808, 1980.

**11. Zierau O, Zenclussen AC, Jensen F:** Role of female sex hormones, estradiol and progesterone, in mast cell behavior. *Front Immunol*, 19 (3): 169, 2012. DOI: 10.3389/fimmu.2012.00169. eCollection 2012

**12. Garcia-Pascual A, Labadia A, Triguero D, Costa G:** Local regulation of oviductal blood flow. *Gen Pharmac*, 27 (8): 1303-1310, 1996.

**13. Rosenberg G, Dirksen G, Gründer HD, Grunert E, Krause D, Stöber M:** Female Genital System. **In,** Rosenberg G (Ed): Clinical Examination of Cattle. 329, Verlag Paul Parey, Berlin and Hamburg, 1979.

**14. International Atomic Energy Agency:** Labarotory Training Manual on Radioimmunoassay in Animal Reproduction. Technical Report Series. 233, Vienna, International Atomic Energy Agency. 2010.

**15. Culling CFA, Allison RT, Barr WD:** Cellular Pathology Technique: Chapter: 12, 4<sup>th</sup> ed., Butterworth & Co., London, 1985.

**16. Enerbach L:** Mast cells in rat gastrointestinal mucosa. 2. Dye-binding and metachromatic properties. *Acta Pathol Microbiol Scand*, 66, 303-312, 1966.

**17. Karnovsky MJ:** A Formaldehyde-glutaraldehyde fixative of high osmolality for use in electron microscopy. *J Cell Biol*, 27, 137A-138A, 1965.

**18. Özen A, Ergün L, Ergün E, Şimşek N:** Morphologycal studies on ovarian mast cells in the cow. *Turk J Vet Anim Sci*, 31 (2): 131-136, 2007.

**19. Weneable JH, Coggeshall R:** A simplified lead citrate stain for use in electron microscopy. *J Cell Biol*, 25, 407-408, 1965.

**20. Bock P:** Romeis Microskopische Tecknik. 17. Aufl. Urban und Scwarzenberg. München, 1989.

**21. Uslu S, Yörük M:** Yerli ördek (*Anas platyrhynchase*) ve kazın (*Anser anser*) alt solunum yolları ve akciğerlerinde bulunan mast hücrelerinin dağilimi ve heterojenitesi üzerine morfolojik ve histometrik araştırmalar. *Kafkas Univ Vet Fak Derg*, 19, 475-482, 2013. DOI: 10.9775/kvfd.2012.8064.

**22. Eren Ü, Aştı RN, Kurtdede N, Sandıkçı M, Sur E:** İnek uterusunda mast hücrelerinin histolojik ve histokimyasal özellikleri ve mast hücre heterojenitesi. *Turk J Vet Anim Sci*, 23 (Suppl-1): 193-201, 1999.

**23. Aştı RN, Kurtdede A, Kurtdede N, Ergün E, Güzel M:** Mast cells in the dog skin: Distribution, density, heterogeneity and influence of fixation techniques. *Ankara Univ Vet Fak Derg*, 52, 7-12, 2005.

24. Özen A, Aştı RN, Kurtdede N: Light and electron microscopic studies on mast cells on the bovine oviduct. *Dtsch Tierarztl Wocenschr*, 109, 412-415, 2002.

**25. Karaca T, Arıkan Ş, Kalender H, Yörük M:** Distribution and heterogeneity of mast cells in female reproductive tract and ovary on different days of the oestrus cycle in Angora goats. *Reprod Domest Anim,* 43 (4): 451-6, 2008.

**26. Chen W, Alley MR, Manktelow MW, Davey P:** Mast cells in the ovine lower respiratory tract: Heterogeneity, morphology and density. *Int Arch Allergy Appl Immunol*, 93, 99-106, 1990.

**27.** Mondejar I, Acuna OS, Izquierdo-Rico MJ, Coy P, Aviles, M: The oviduct: Functional genomic and proteomic approach. *Reprod Domest Anim*, 47, 22-29, 2012.

**28.** Dvorak AM, Kissell S: Granule changes of human skin mast cells characteristicof piecemeal degranulation and associated with recovery during wound healing in situ. *J Leukocyte Biol*, 49, 197-210, 1991.