

# **Case report**

## Isolated posterior malleolus fracture: a rare injury mechanism

#### Sancar Serbest<sup>1,&</sup>, Uğur Tiftikçi<sup>1</sup>, Hacı Bayram Tosun<sup>2</sup>, Engin Kesgin<sup>3</sup>, Metin Karataş<sup>4</sup>

<sup>1</sup>Department of Orthopaedics and Traumatology, Faculty of Medicine, Kırıkkale University, Kırıkkale, Turkey, <sup>2</sup>Department of Orthopaedics and Traumatology, Faculty of Medicine, Adiyaman University, Adiyaman, Turkey, <sup>3</sup>Anamed Private Hospital, Department of Orthopaedics and Traumatology, Mersin, Turkey, <sup>4</sup>Beypazarı State Hospital, Department of Orthopaedics and Traumatology, Ankara, Turkey

<sup>&</sup>Corresponding author: Sancar Serbest, Department of Orthopaedics and Traumatology, Faculty of Medicine, Kirikkale University, Kirikkale, Turkey

Key words: Ankle, fracture, posterior malleolar fractures, Ottawa Ankle Rules, Ankle sprain, isolated

Received: 30/12/2014 - Accepted: 06/02/2015 - Published: 12/02/2015

#### Abstract

Sprain of the ankle is undoubtedly a common injury during athletic activity, and the sprain can be also associated with fracture of the ankle. Isolated posterior malleolus fracture is a very rare condition, which is usually missed. Here, we are presenting a 37 years old female patient, who suffered injury secondary pressing on brake pedal during collision in a traffic accident. Clinical evaluation is based on Ottawa Ankle Rules and a fracture is diagnosed; patient is started on daily activities at postoperative Week 8. This study aims to emphasize that Ottawa Ankle Rules are usually efficient for evaluating fractures of ankle, but clinicians should always make a detailed physical examination.

#### Pan African Medical Journal. 2015; 20:123 doi:10.11604/pamj.2015.20.123.6046

This article is available online at: http://www.panafrican-med-journal.com/content/article/20/123/full/

© Sancar Serbest et al. The Pan African Medical Journal - ISSN 1937-8688. This is an Open Access article distributed under the terms of the Creative Commons Attribution License (http://creativecommons.org/licenses/by/2.0), which permits unrestricted use, distribution, and reproduction in any medium, provided the original work is properly cited.



## Introduction

Ankle is most commonly injured during sportive activities [1]. Among all patients referring to Emergency Room at U.S., sprain is the most common injury of ankle, while prevalence of ankle fracture is 0.1 to 0.2% [2]. Isolated posterior malleolus fracture is a rare form of ankle fractures, and plantar flexion and axial sprain is the underlying mechanism, which is not included in the classification systems [3]. Exact pathophysiological mechanism is unclear, although it is usually with ligament injury [4].

## **Patient and observation**

Wearing heals, the 37 years old female patient referred to Emergency room for pain in the right ankle secondary to pushing the brake pedal during a traffic accident. On the physical examination, patient was ambulatory, although minimal limping was observed in right lower limb, and no swelling was noted on the ankle. Local tenderness was not found at medial and lateral malleolar localizations. Fibular compression test was negative and no tenderness was palpated on the fibula. On baseline radiographies, no fracture was observed and soft tissue injury was considered (Figure 1). Patient referred to Orthopedics outpatient clinic 2 days later, since pain persisted at the ankle. Patient was examined again according to Ottawa criteria. In addition to findings identified above, patient could not walk even for 4 steps. Radiographies were re-evaluated. Computed tomography was scanned. A bone fragment with 25% separation was observed on the posterior malleolus and the fragment was also extending to articular surface (Figure 2). Spinal anesthesia was induced. One compression screw was fasted at posteroanterior orientation and the fracture was fixed (Figure 3). Ankle exercises were started at early postoperative course. Patient was mobilized with two crutches for 3 weeks without bearing load. Patient was allowed bearing load at Week 6, as long as patient could tolerate. Patient could be mobilized without crutches at Week 8. On final radiographies, union was verified and ROM of the ankle was intact (Figure 4). AOFAS (American Orthopedic Foot and Ankle Society) score was 96.

#### Discussion

Isolated posterior malleolus fracture is a very rare condition, which is usually missed. It is first introduced by Tobin [5] in 1943 as "parachute jumper's fracture". All fractures of ankle are associated by posterior malleolus fracture by 14 to 44 percent [6], while isolated posterior malleolus fractures account only 1% of them [7,8]. Isolated posterior malleolus fractures are secondary to compression and axial loading mechanism, along with over-tension of the posterior syndesmosis ligament, and this type of fracture is not included in the classification system introduced by Lauge-Hansen [7]. Ebrahim et al. [9] demonstrated that symptomatic nonunion of posterior malleolus fracture cannot be visualized on conventional anteroposterior radiographies and Lateral projection should be scanned while ankle is externally rotated by 50 degrees. Büchler et al. [10] conducted a study, where posterior malleolus fractures were evaluated on computed tomography (CT) scans and plain radiography, and authors demonstrated that CT has better reliability and accuracy. Conventional anteroposterior and lateral radiographies were scanned for our patient, who referred to Emergency Room, and posterior malleolus fracture was missed. Management of intra-articular fractures of the lower limb is to gain a functioning as close as possible to the native ROMs of the ankle.

Fracture is reduced in a stable manner and patient should be mobilized and weight should be born as soon as possible in the postoperative course in order to achieve this aim. Reduction of posterior malleolus is very important, since the structure carries heavy load during walk, although it has a small intra-articular surface [11-14].

Although management of ankle fractures, which are associated with posterior malleolus fracture, has been defined by many authors, there is still no consensus on classification of the fracture, indications of surgery, operation technique and the best treatment algorithm, also including functional outcomes [15]. The widely accepted view is that the size of the fragment is the principal factor for the indication of surgery. If the fragment involves more than 25 to 30% of the articular surface, many surgeons recommend fixation for posterior malleolus fracture [13, 16-18]. There are also surgeons claiming that all posterior malleolus fractures should be fixed, since this approach will lead to better posterior syndesmotic stability. Heim [19] recommended surgical fixation for all posterior malleolus fractures, excluding tibial posterior rim fractures. Langenhuijsen et al. [20] recommended that all displaced posterior malleolus fractures should be fixed irrespective of the size, after lateral and medial malleolus are fixed. Donken et al. conducted a study with 20 years of follow-up period, and authors demonstrated that there is statistically significant relation between the severity of the displacement between tibiothalar contact area percent and fragments and clinical outcomes of isolated posterior malleolus fracture and conservative treatment is also associated with good clinical and radiological outcomes [4]. Atraumatic arthritis developed more frequently in fractures of the ankle, if they are associated with the posterior malleolus fracture. Stress-induced changes secondary to loading on articular surface are blamed for articular changes, which occur after posterior malleolus fractures [21]. Unnecessary examinations will not be ordered at emergency rooms and risk of missing the fracture will be minimized, if clinical evaluation is bade don Ottawa Ankle rules, which are introduced by Stiell et al. [22]. The fracture was also missed for the patient, who referred to emergency room and was diagnosed with soft tissue injury. Next, patient referred to Orthopedics outpatient clinic and fracture was considered and CT was ordered, when the patient was examined in the light of Ottawa Ankle Rules. Posterior malleolus fracture was visualized, which was involving >25% of the articular surface. Fixation was made using compression screw, which was placed on posteroanterior orientation.

## Conclusion

Recently, normal anatomic mortis and restoration of anatomic tibiothalar contact area are significant factors to gain a good functional outcome, after ankle injury is managed. Clinicians should always consider possibility of posterior malleolus fracture for patients, who refer to emergency room for pain and swelling during loading along with sprain of the ankle, although this type of fracture cannot be clearly visualized on radiographies.

## **Competing interests**

The authors declare no competing interests.

#### Authors' contributions

All authors have read and agreed to the final version of this manuscript and have equally contributed to its content and to the management of the case.

#### Figures

**Figure 1**: on direct x-ray examination in Emergency room. Anteroposterior (a) and lateral X-ray of the ankle

**Figure 2**: a bone fragment with 25% separation was observed on the posterior malleolus and the fragment was also extending to articular surface a) sagitta; I b) aksiyal; c) Koronal

**Figure 3**: closed reduction and One compression screw was fasted at posteroanterior orientation and the fracture was fixed. Anteroposterior (a) and lateral X-ray of the ankle

Figure 4: on final radiographies, union was verified

#### References

- Nelson AJ, Collins CL, Yard EE, Fields SK, Comstock RD. Ankle injuries among United States high school sports athletes, 2005-2006. J Athl Train. 2007; 42(3):381-87. PubMed | Google Scholar
- De Vries JS, Wijgman AJ, Sierevelt IN, Schaap GR. Long-term results of ankle fractures with a posterior malleolar fragment. J Foot Ankle Surg. 2005; 44(3):211-17. PubMed | Google Scholar
- Van den Bekerom MP, Haverkamp D, Kloen P. Biomechanical and clinical evaluation of posterior malleolar fractures: a systematic review of the literature. J Trauma. Jan 2009; 66(1):279-84. PubMed | Google Scholar
- Donken CC, Goorden AJ, Verhofstad MH, Edwards MJ, van Laarhoven CJ. The outcome at 20 years of conservatively treated "isolated"posterior malleolar fractures of the ankle. a case series. J Bone Joint Surg. 2011; 93(12):1621-25.
  PubMed | Google Scholar
- 5. Tobin WJ. Paratrooper fracture. Arch Surg. 1943; 46:780-83. PubMed | Google Scholar
- Jaskulka RA, Ittner G, Schedl R. Fractures of the posterior tibial margin: their role in the prognosis of malleolar fractures. J Trauma. 1989; 29(11):1565-70. PubMed | Google Scholar
- Boggs LR. Isolated posterior malleolar fractures. Am J Emerg Med. 1986; 4(4):334-36. PubMed | Google Scholar
- Koval KJ, Lurie J, Zhou W, Sparks MB, Cantu RV, Sporer SM, et al. Ankle fractures in the elderly: what you get depends on where you live and who you see? J Orthop Trauma. 2005; 19(9):635-39. PubMed | Google Scholar
- Ebraheim NA, Mekhail AO, Haman SP. External rotation- lateral view of the ankle in the assessment of the posterior malleolus. Foot Ankle Int. 1999; 20(6):379-83. PubMed | Google Scholar

- Büchler L, Tannast M, Bonel HM, Weber M. Reliability of radiologic assessment of fracture anatomy at the posterior tibial plafond in malleolar fractures. J Orthop Trauma. 2009; 23(3):208-12. PubMed | Google Scholar
- Amorosa LF, Brown GD, Greisberg J. A surgical approach to posterior pilon fractures. J Orthop Trauma. 2010; 24(3):188-93. PubMed | Google Scholar
- Carmont MR, Davies MB. Buttress plate stabilization of posterior malleolar ankle fractures: a familiar technique through an unfamiliar approach. Curr Orthop. 2008; 22:359-64. PubMed | Google Scholar
- Forberger J, Sabandal PV, Dietrich M, Gralla J, Lattmann T, Platz A. Posterolateral approach to the displaced posterior malleolus: functional outcome and local morbidity. Foot Ankle Int. 2009; 30(4):309-14. PubMed | Google Scholar
- Mingo-Robinet J, López-Durán L, Galeote JE, Martinez- Cervell C. Ankle fractures with posterior malleolar fragment: management and results. J Foot Ankle Surg. 2011; 50(2):141-45. PubMed | Google Scholar
- Erdem MN, Erken HY, Burc H, Saka G, Korkmaz MF, Aydogan M. Comparison of Lag Screw Versus Buttress Plate Fixation of Posterior Malleolar Fractures. Foot Ankle Int. 2014; 35(10):1022-30. PubMed | Google Scholar
- Ferries JS, DeCoster TA, Firoozbakhsh KK, Garcia JF, Miller RA. Plain radiographic interpretation in trimalleolar ankle fractures poorly assesses posterior fragment size. J Orthop Trauma. 1994; 8(4):328-31. PubMed | Google Scholar
- Miller AN, Carroll EA, Parker RJ, Helfet DL, Lorich DG. Posterior malleolar stabilization of syndesmotic injuries is equivalent to screw fixation. Clin Orthop Relat Res. 2010; 468(4):1129-35.
  PubMed | Google Scholar
- De Vries JS, Wijgman AJ, Sierevelt IN, Schaap GR. Long-term results of ankle fractures with a posterior malleolar fragment. J Foot Ankle Surg. 2005; 44(3):211-17. PubMed | Google Scholar
- Heim UF. Trimalleolar fractures: late results after fixation of the posterior fragment. Orthopedics. 1989; 12(8):1053-59.
  PubMed | Google Scholar
- Langenhuijsen JF, Heetveld MJ, Ultee JM, Steller EP, Butzelaar RM. Results of ankle fractures with involvement of the posterior tibial margin. J Trauma. 2002; 53(1):55-60. PubMed | Google Scholar
- Jarde O, Vives P, Havet E, Gouron R, Meunier W. Malleolar fractures: predictive factors for secondary osteoarthritis (Retrospective study of 32 cases). Acta Orthop Belg. 2000; 66(4):382-88. PubMed | Google Scholar
- 22. Stiell IG, Greenberg GH, McKnight RD, Nair RC, Mc-Dowell I, Worthington JR. A study to develop clinical decision rules for the use of radiography in acute ankle injuries. Ann Emerg Med. 1992; 21:384-90. **PubMed | Google Scholar**

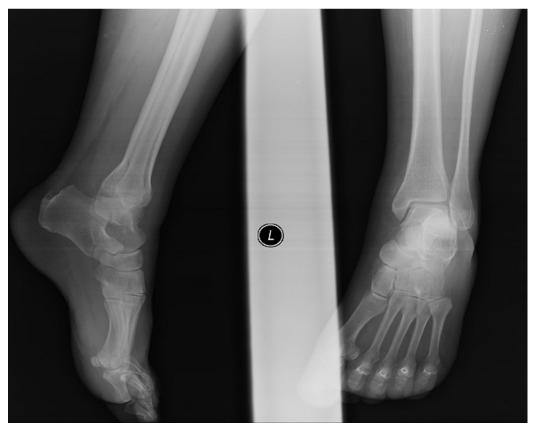

Figure 1: on direct x-ray examination in Emergency room. Anteroposterior (a) and lateral X-ray of the ankle

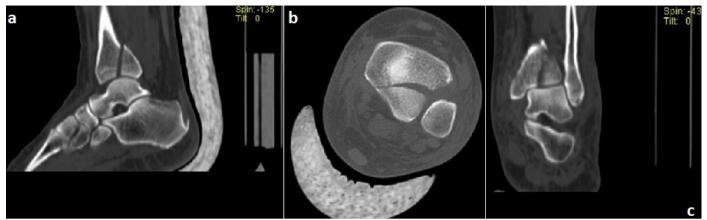

Figure 2: a bone fragment with 25% separation was observed on the posterior malleolus and the fragment was also extending to articular surface a) sagitta; l b) aksiyal; c) Koronal

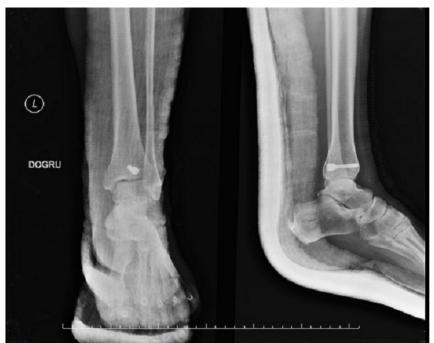

Figure 3: closed reduction and One compression screw was fasted at posteroanterior orientation and the fracture was fixed. Anteroposterior (a) and lateral X-ray of the ankle

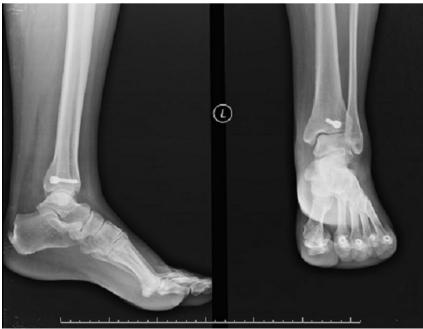

Figure 4: on final radiographies, union was verified